## Bones of the Skeleton



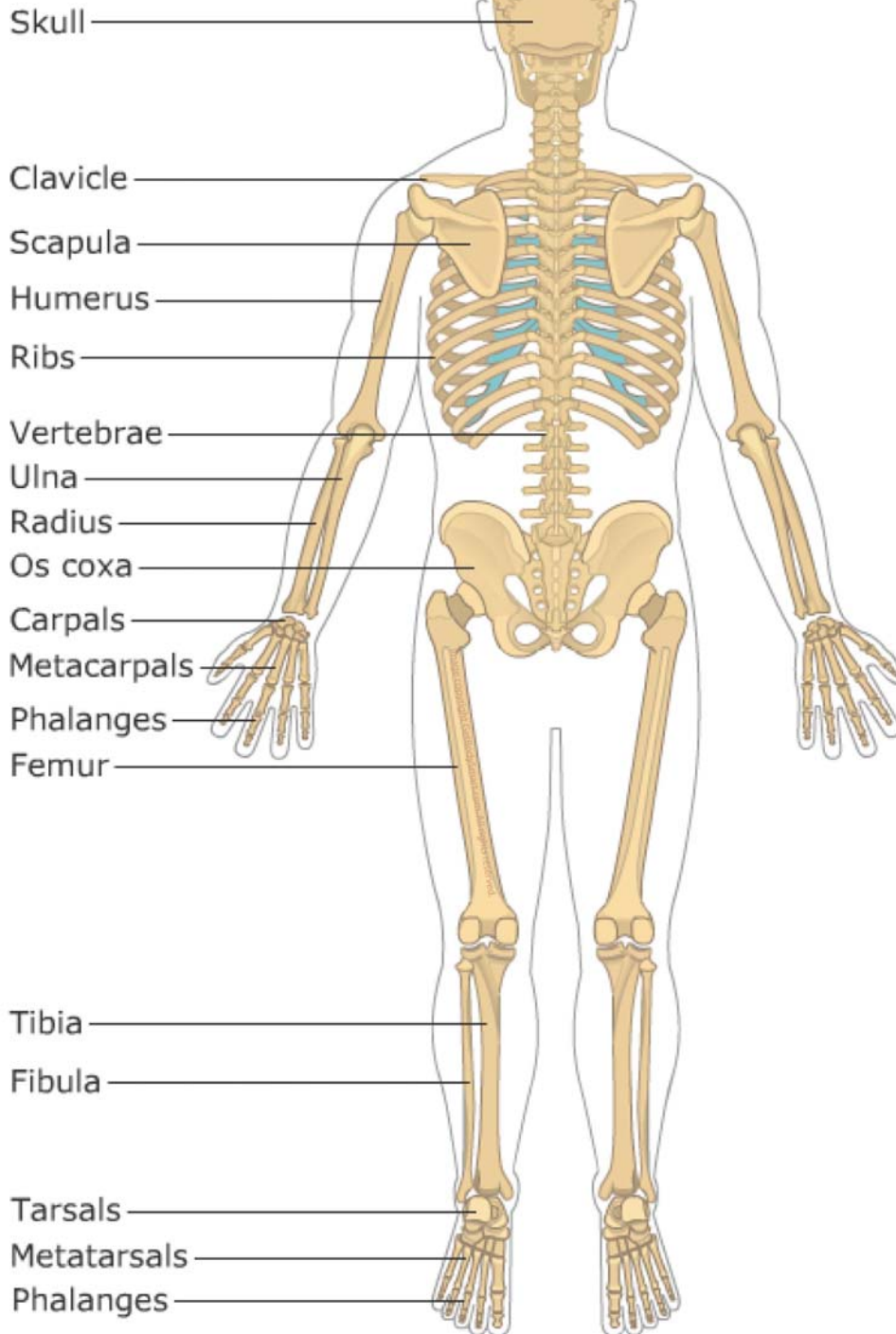

## Vertebral Column

Cervical vertebrae

Thoracic vertebrae

Lumbar vertebrae

Sacrum & coccyx

